## Sexual and Domestic Violence: How Telehealth is Improving Survivor Care

Shannon Scott, BSN, RN, SANE-A, SANE-P, FN-CSp. Forensic Nurse Examiner Program Coordinator

#### **McLeod Health**

The Choice for Medical Excellence



01

Define Forensic Nurse Examiner 02

Articulate the role of the FNE

03

Understand the prevalence of sexual and domestic violence in SC

04

Describe how asynchronous telehealth is used in forensic nursing

## Objectives

Warning

Due to the nature of today's discussion, graphic language and photos will be used that may be disturbing to some participants.

# What is a Forensic Nurse Examiner?

"A forensic nurse is a *Registered or Advanced Practice Nurse who has received specific education and training.* Forensic nurses provide specialized care for patients who are experiencing acute and long-term health consequences associated with victimization or violence, and/or have unmet evidentiary needs relative to having been victimized or accused of victimization. In addition, forensic nurses provide consultation and testimony for civil and criminal proceedings relative to nursing practice, care given, and opinions rendered regarding findings. *Forensic nursing care is not separate and distinct from other forms of medical care, but rather integrated into the overall care needs of individual patients."* 

-International Association of Forensic Nurses

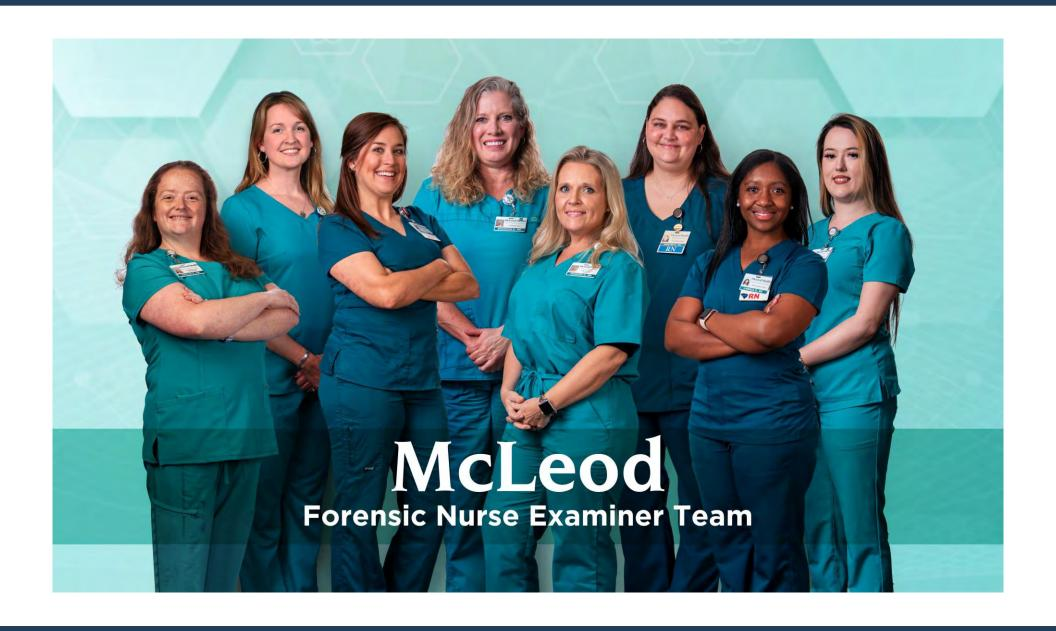

#### Who Are We?

#### Established in 2022

8 FNEs (4FT and 4PRN)

3 medical directors

24/7/365 coverage

#### Pee Dee Region

- 9 Counties
- 7 McCleod medical facilities
- Multiple non-McLeod medical facilities
- 34+ law enforcement agencies
- 2 SA/DV shelters
- 3 CACs

SANE Training Program-State-wide

#### What Do We Do?

The McLeod Health Forensic Nurse Examiner Team delivers compassionate, expert care to victims of violence and neglect by utilizing the most up-to-date, evidence-based, trauma-informed, and patient centered forensic nursing practices.

#### Benefits

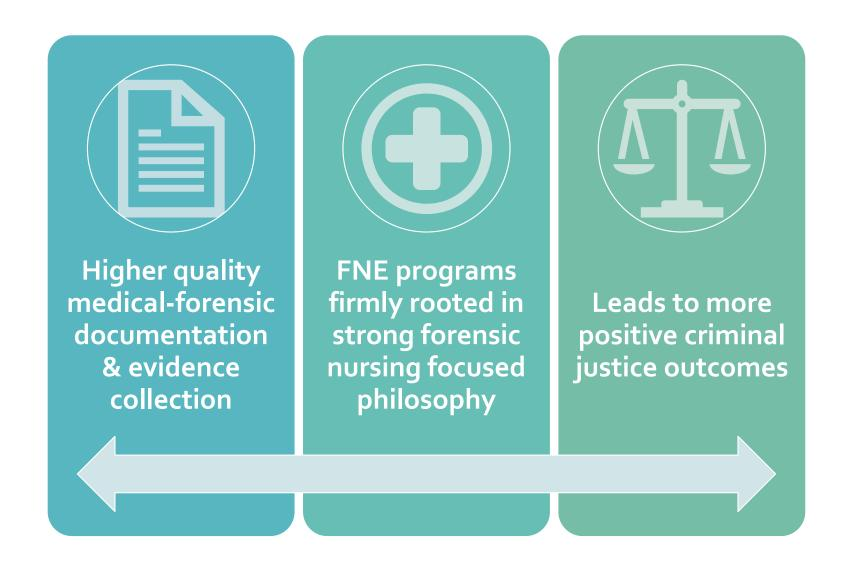

## South Carolina Crime Rates 2022

Annual Report

SLED

#### Sexual Battery - 2,374

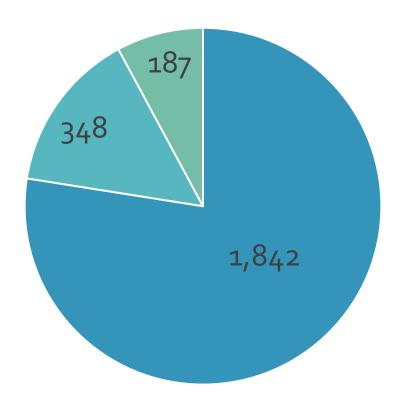

■ Forcible rape

Sodomy

Sexual assault with an object

#### Other Sexual Violence Crimes Against Persons

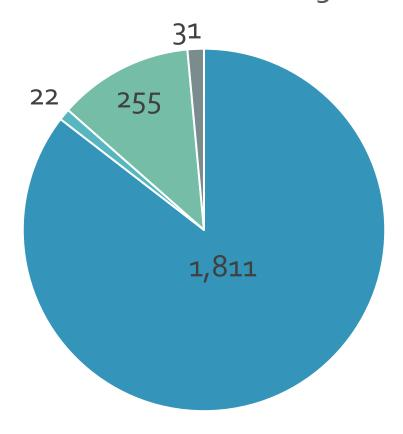

■ Forcible fondling ■ Incest ■ Statutory rape ■ HT commercial sex acts

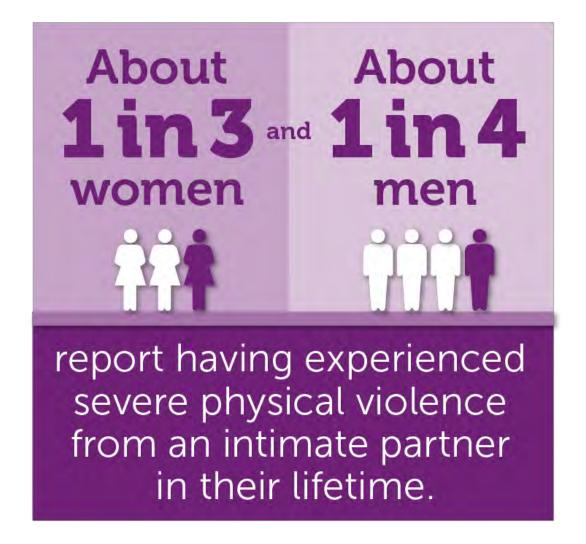

(CDC, 2022)

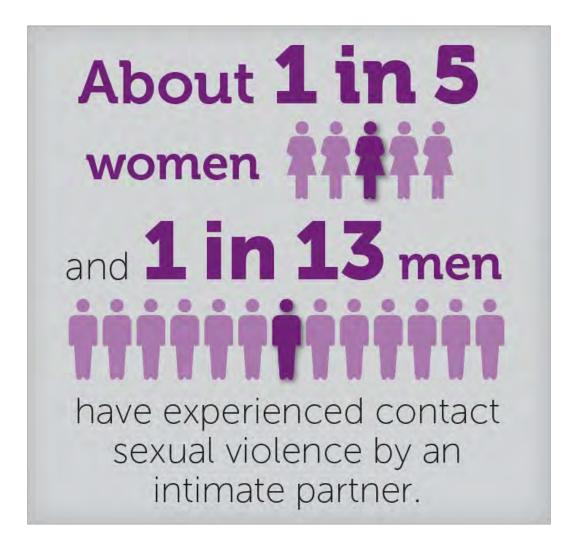

(CDC, 2022)

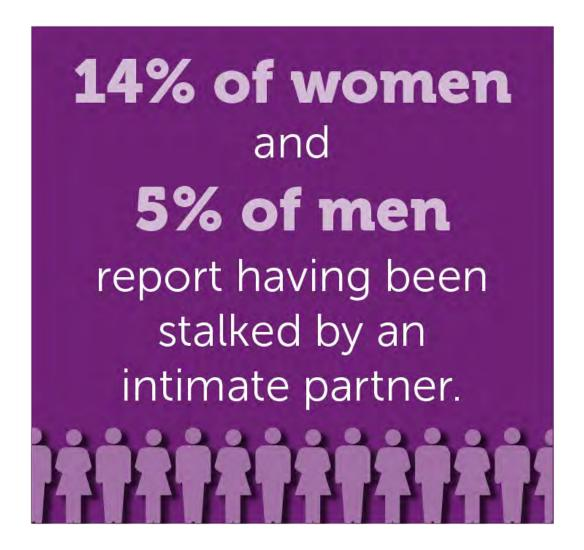

(CDC, 2022)

2022 Intimate Partner Assaults

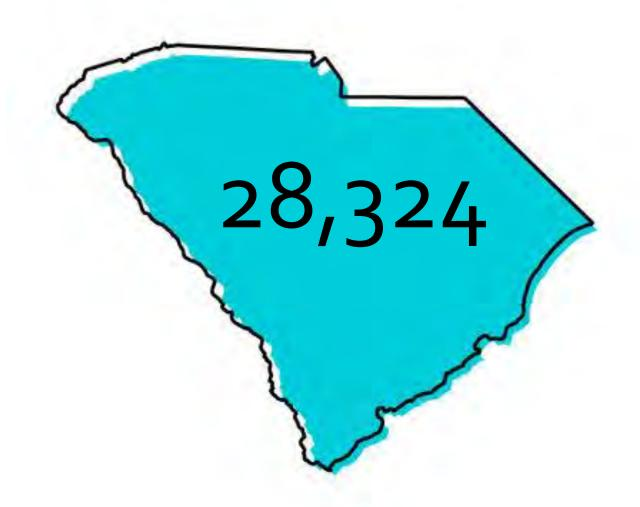

# A Forensic Patient Presents to the ED...

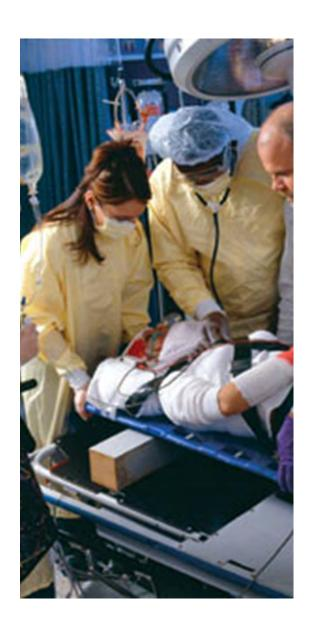

Medical care always takes precedence over a forensic exam



Interview, collection of evidence, photographic documentation

# The Forensic Exam



Prophylactic treatment for STIs, emergency contraception, and ID and treat patients at risk for HIV



Provide referrals, as indicated



Educate patient through conversation and written discharge instructions



Complete forensic report



Complete photographic documentation report



Notify any referral agencies needed



Perform follow-up exams, if warranted



Court testimony

#### After the exam

# Report Sensitivity

#### Description of Contact Between Victim and Reported Assailant Penetration of vagina by: Penis ☐ No ☐ Yes ☐ Attempted □ Unknown ☐ No ☐ Yes ☐ Attempted ☐ Unknown Finger Object ☐ No ☐ Yes ☐ Attempted ☐ Unknown #2 #3 Penetration of anus by: □ Unknown ☐ No ☐ Yes ☐ Attempted Penis ☐ No ☐ Yes ☐ Attempted ☐ Unknown Finger ☐ No ☐ Yes ☐ Attempted ☐ Unknown Object #2 #3 Oral copulation of genitals: ☐ Yes ☐ Attempted Of patient ☐ Unknown Of reported □ No □ Yes □ Attempted □ Unknown assailant #2 #3 Non-genital acts: Licking ☐ Yes ☐ Attempted ☐ Unknown ☐ Yes ☐ Attempted Kissing ☐ Unknown Suction injury ☐ No ☐ Yes ☐ Attempted ☐ Unknown ☐ No ☐ Yes ☐ Attempted ☐ Unknown Biting Fondling ☐ No ☐ Yes ☐ Attempted □ Unknown #2 #3 Other acts: Masturbation ☐ No ☐ Yes ☐ Attempted Photographs ☐ No ☐ Yes ☐ Attempted ☐ Unknown

#### Female Genitalia

☐ Not applicable

☐ No acute findings noted

All anal findings documented on "Anus" diagram

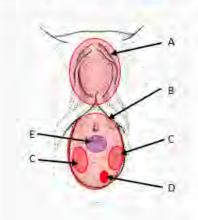

PHOTO	MAP	LOCATION	FINDING/DESCRIPTION	SIZE*	ORIGIN**	REFLECTIVE OF***
	A	Clitoral hood and clitoris	Generalized swelling and bruising noted to the area, Consistent with blunt force trauma.	N/A	Unknown	PEF, AT
	В	Vulva	Circumferential generalized redness. Bright red in color with areas of beefy redness noted between 2-3 and 9-10 o'clock.	N/A	Unknown	PEF, AT
	c	Bi-lateral labia majora sulci	Open wound beds. One to each lateral side of the hymen. Both circular/oyal in shape and bright red in color. No active bleeding noted	N/A	Unknown	PEF, AT
	D	Left posterior commissure	Area of discoloration. Beefy red In color, circular in shape, and with a defined edge.	N/A	Unknown	PEF, AT
	E	Hymen between 10-2 o'clock	Swelling and bruising noted. Area is red and purple in color. Consistent with blunt force trauma.	N/A	Unknown	PEF, AT

# Secure Digital Forensic Imaging

SDFI

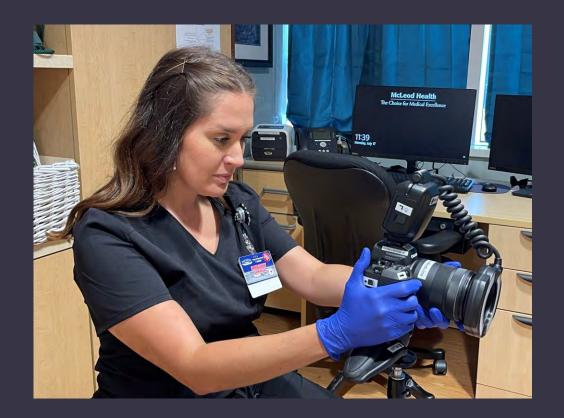



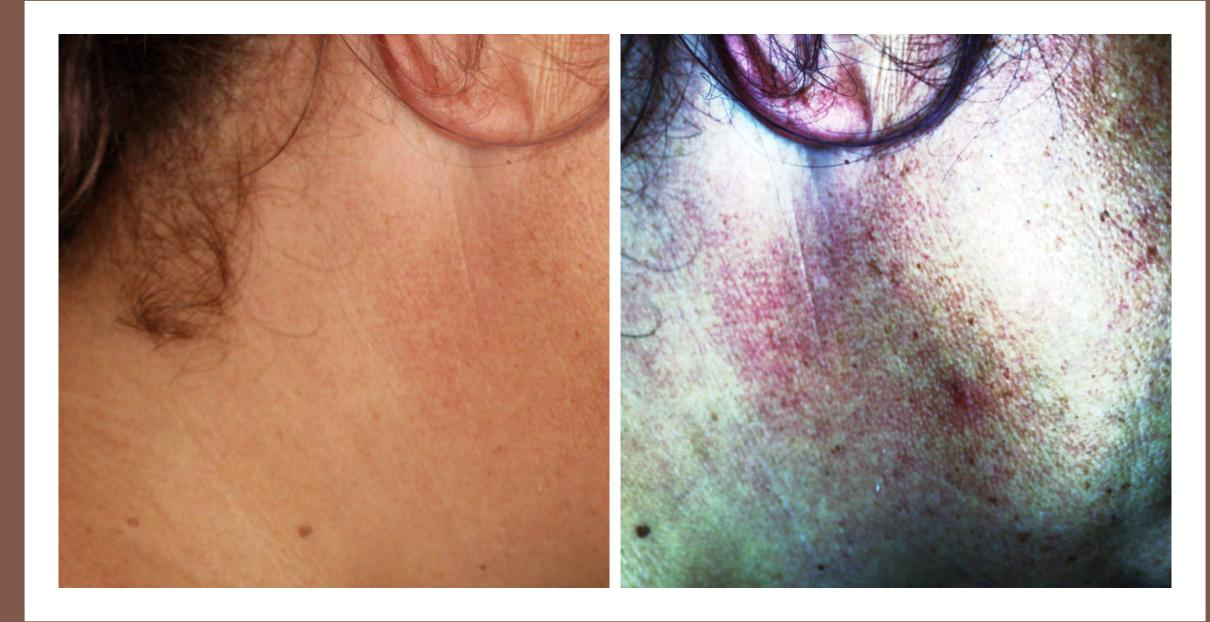

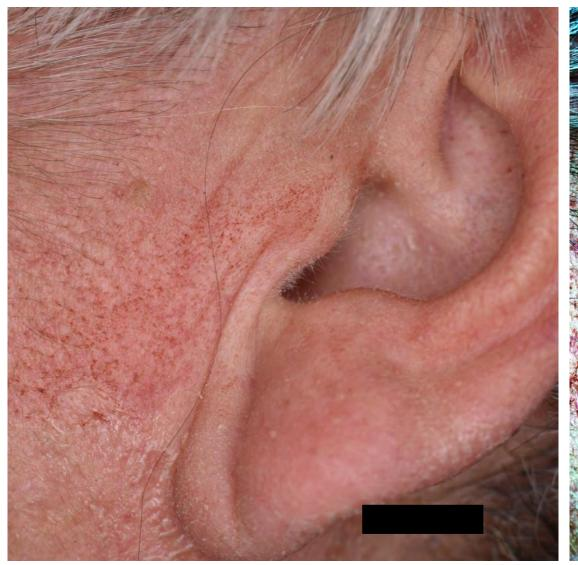

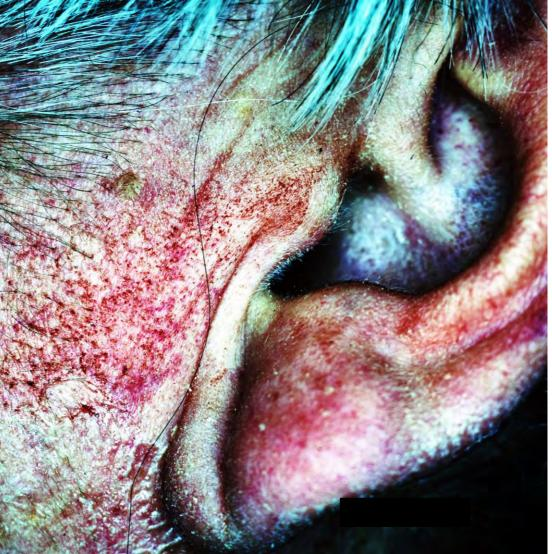

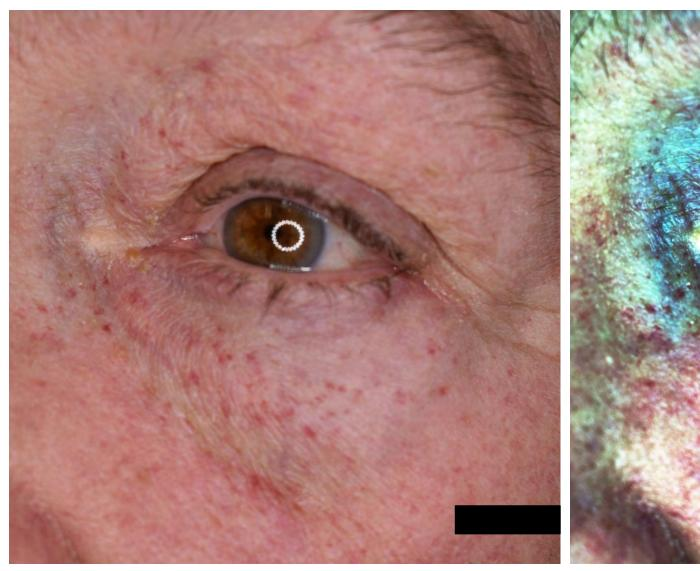

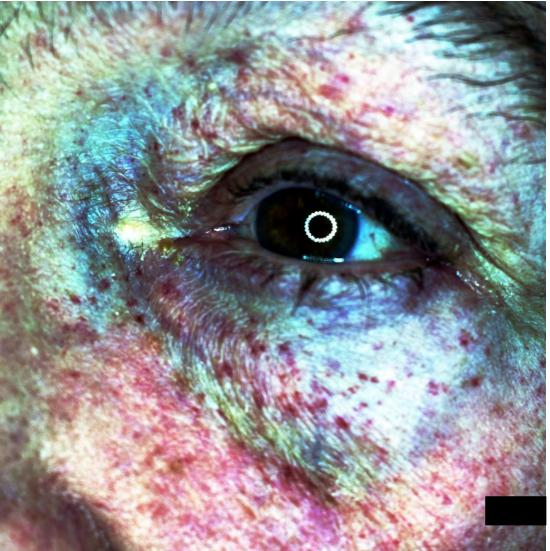



All preliminary reports will go through a 2nurse peer review prior to a final report being generated



Once complete, the investigating agency/detective will be notified the report is ready. A passphrase is given verbally for them to access report



Identification photos only will be included in the final report. All other photos will require a search warrant for release

#### Final Report

### Passphrase System

#### Patient's last name

• cities

#### Patient's first name

• foods

#### FNE's first name

colors

Last for digits of the patient's CSN

Dallas Jelly Saffron 6789





# Contact Information

**Shannon Scott** 

BSN, RN, SANE-A, SANE-P, FN-CSp

Forensic Nurse Examiner Program Coordinator

(O) 843-777-5219

(C) 540-273-0696

shannon.scott@mcleodhealth.org

#### References

- CDC (2022)Retrieved November 10, 2023, from <u>https://www.cdc.gov/violenceprevention/intimatepartnerviolence/fastfact.html</u>
- Crime in South Carolina Annual Report for 2022. South Carolina Law Enforcement Division. (2023, November). <a href="https://www.sled.sc.gov/forms/statistics/2022%20Crime%20in%20South%20Carolina.pdf">https://www.sled.sc.gov/forms/statistics/2022%20Crime%20in%20South%20Carolina.pdf</a>
- Markowitz, J. (2010). A Prosecutor's Reference: Medical Evidence and the Role of Sexual Assault Nurse Examiners in Cases Involving Adult Victims. AEQuitas.
- *SDFI®-Telemedicine*. SDFI®-TeleMedicine Forensic Photo Documentation System. (n.d.). <a href="https://sdfi.com/">https://sdfi.com/</a>